GATTU RAMESH

02/10/2021 10:12:31

59 Years Male

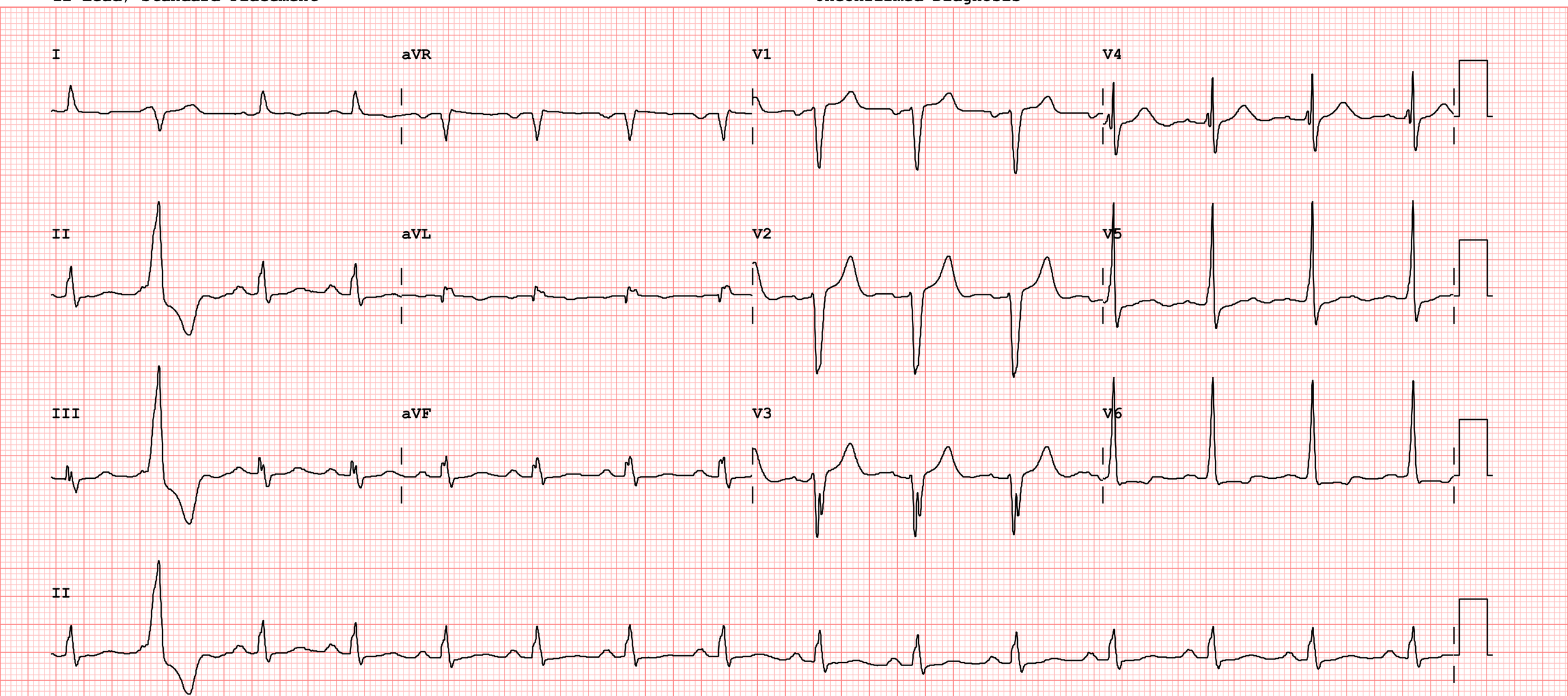
SRINIVASA HEART CENTRE,HNK,WGL.

Rate	88	.	SINUS RHYTHM.....normal P axis, V-rate 50- 99
RR	682	.	VENTRICULAR PREMATURE COMPLEX.....V complex w/ short R-R interval
PR	175	.	PROBABLE LEFT ATRIAL ENLARGEMENT.....P >50mS, <-0.10mV V1
QRSD	113	.	ANTERIOR INFARCT, OLD.....Q >40mS, abnormal ST-T, V2-V5
QT	394	.	BORDERLINE REPOLARIZATION ABNORMALITY.....ST dep & abnormal T
QTcB	477	.	BASELINE WANDER IN LEAD(S) V6
QTcF	448		
--AXIS--			
P	73		
QRS	32		
T	103		

- ABNORMAL ECG -

12 Lead; Standard Placement

Unconfirmed Diagnosis



Device: Speed: 25 mm/sec Limb: 10 mm/mV Chest: 10.0 mm/mV

F 60~ 0.15-150 Hz

100B CL P?